Appendix 5:

1) Examples of negative staining for PrPD (with BG4) in brain of two sheep challenged with atypical scrapie and clinically healthy.



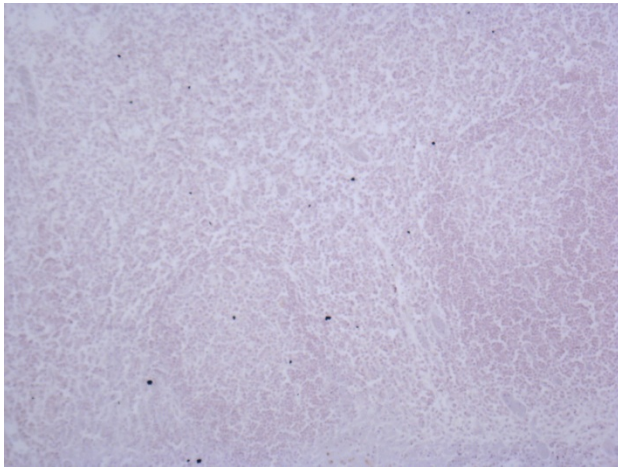

Appendix 5

2) Example of negative staining for PrPD (with BG4) of tonsil from sheep challenged with atypical scrapie.



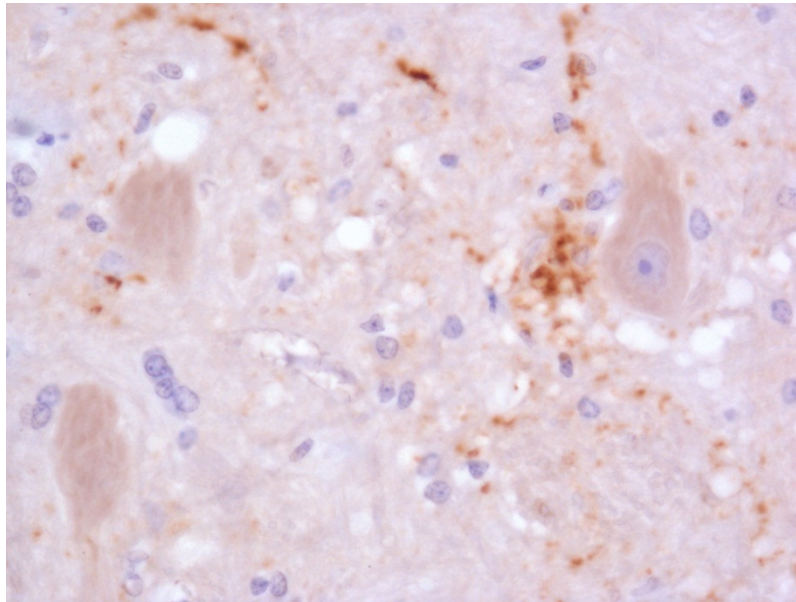

Appendix 5

3) Example of a clinically positive atypical scrapie sheep, medulla stained for PrPD with antibody P4.



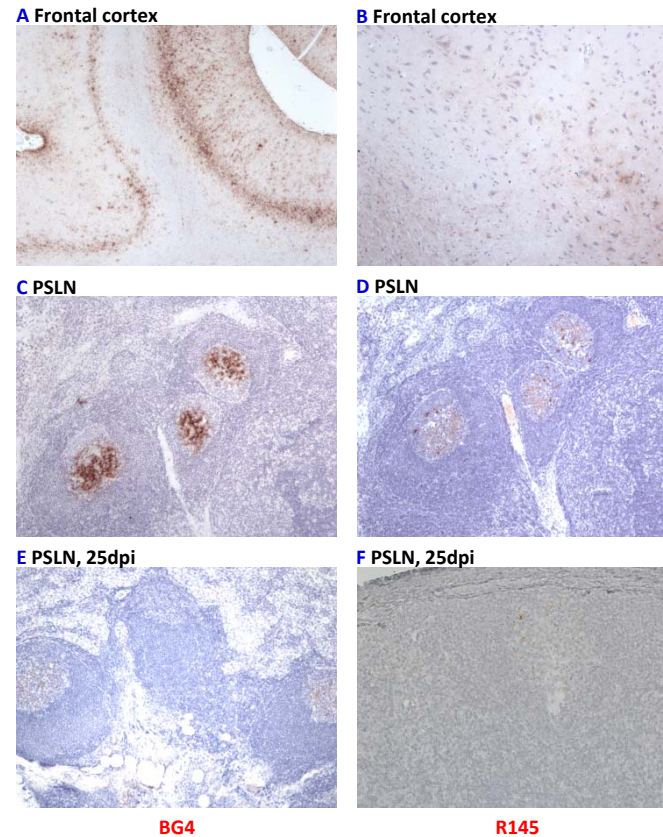

Appendix 5

4) Classical scrapie positive controls in brain and lymph node with two different antibodies, BG4 and R145